

## CASE REPORT

## Emberger Syndrome – A Family History Over 3 Generations

Laura Rügsegger<sup>1\*</sup>, Urs Schanz<sup>2</sup>, Katja Seipel<sup>3</sup>, Thomas Pabst<sup>3</sup>, Jürg Schwegler<sup>4</sup>, Elisabeth Schmidt<sup>5</sup>, Adrian Schmidt<sup>1</sup>

## ABSTRACT

**Introduction:** Haploinsufficiency of *GATA2* leads to impaired genesis and function of hematopoietic stem and progenitor cells, resulting in impairment of all subsequent blood cell lineages. Germline mutations in *GATA2* are transmitted by autosomal-dominant inheritance. Leading clinical symptoms of *GATA2* deficiency syndromes are immunodeficiency, infections (mainly nontuberculous mycobacteria and human papillomavirus), predisposition to myelodysplastic syndrome (MDS) or acute myeloid leukemia (AML), pulmonary alveolar proteinosis (PAP) and primary lymphedema. *GATA2* mutations underlie not only Emberger syndrome (primary lymphedema and MDS), but also other syndromes like monocytopenia and mycobacterial infections syndrome (MonoMAC), dendritic cell/monocytopenia/natural killer (NK)-cell/B-cell lymphoid deficiency (DCML) and familial MDS/AML syndrome. We report the history of a Swiss family with Emberger syndrome extending over three generations. In addition, a review of the literature on *GATA2* deficiencies is provided.

**Methods:** Based on a general practitioner's observation of father and son sharing similar declined blood values and lymphedema, we examined the whole family for the presence of *GATA2* mutation and a possible genotype-phenotype correlation. Publications on *GATA2* deficiencies were researched on the PubMed database.

**Results:** Six family members were diagnosed with *GATA2* mutation, demonstrating individually variable penetrance and diversity of leading symptoms.

**Conclusion:** Careful investigation of personal and family history, as well as meticulous examination, led to suspicion of the rare diagnosis of familial Emberger syndrome. Early diagnosis is mandatory for appropriate disease management.

**Keywords:** *GATA2* mutation, Emberger syndrome, familial myelodysplastic syndrome (MDS), lymphedema

## INTRODUCTION

Genetic predisposition to myelodysplastic syndromes (MDS) and acute myeloid leukemia (AML) has been an emerging topic over recent years. Mutations in the *GATA2* gene were found to be the common genetic cause of four syndromes: Emberger syndrome,<sup>1</sup> mycobacterial infections (MonoMAC) syndrome,<sup>2</sup> dendritic cell/monocytopenia/natural killer (NK)-cell/B-cell lymphoid deficiency (DCML)<sup>3</sup> and familial MDS/AML.<sup>4</sup> Additionally, *GATA2* deficiency has been linked to aplastic anemia<sup>5</sup> and chronic neutropenia.<sup>6</sup> Patients may present with manifestations that overlap the clinically described syndromes<sup>2,7,8</sup> and are thus all considered part of a single autosomal dominant genetic disorder with varying presentations.<sup>7</sup> The clinical presentation of individuals with germline *GATA2* mutations is heterogeneous. Some present without any hematopoietic or organ system manifestations prior to the development of MDS or AML,<sup>4,7,9</sup> while others may have features of the syndromic presentations (Figure 1):

- Emberger syndrome, first described in 1979,<sup>10</sup> classically features primary lymphedema, sensorineural deafness, cutaneous warts and a predisposition for MDS/AML. A low CD4/CD8 T-cell ratio is also associated with the disease.<sup>1</sup>
- MonoMAC syndrome is characterized by profound monocytopenia, B-cell and NK-cell deficiency, resulting in immunodeficiency, and infection with *Mycobacterium avium* complex, a predisposition for MDS/AML.<sup>11</sup> In addition, it is associated with susceptibility to (disseminated) infection with other nontuberculous mycobacteria (NTM), viral and fungal infections, and pulmonary alveolar proteinosis. Several autoimmune phenomena and other rheumatologic symptoms have been described.<sup>12,13</sup>
- DCML deficiency is similar to MonoMAC syndrome but with additional dendritic cell (DC) deficiency.<sup>13</sup>

<sup>1</sup> City Hospital Waid and Triemli Hematology/Oncology Zurich, Switzerland  
<sup>2</sup> University Hospital Hematology/Oncology Zurich, Switzerland  
<sup>3</sup> Inselspital Bern University Hospital Oncology Research Lab, Bern, Switzerland  
<sup>4</sup> General Practitioner Affoltern a. A. Zurich, Switzerland  
<sup>5</sup> Kantonsspital Baden Baden, Switzerland

**Institution:** Stadtspital Triemli Oncology/Hematology Birmensdorferstr. 497 8063 Zürich  
 Tel: +41 44 416 11 11

\*Corresponding author  
 Laura Rügsegger  
 City Hospital Waid and Triemli Hematology/Oncology Zurich, Switzerland  
 Email: lauraruegsi@gmail.com  
 Tel: +41 79 817 34 44

DOI: 10.36000/hbT.OH.2022.14.092  
 ISSN: 2673-2092 (Print) and 2673-2106 (Online)

This article was received on October 26, 2022.  
 This article was accepted on December 2, 2022.  
 This article was published on XX, 2022.

Rügsegger L, Schanz U, Seipel K, et al. Emberger Syndrome – A Family History Over 3 Generations. *healthbook TIMES Onco Hema*. 2022;14(4):XX-XX.

For patients presenting with MDS at a young age of <45–50<sup>14,15</sup> years without a history of chemotherapy or radiation therapy and/or who have a family history suggestive of a familial predisposition (including nonhematological manifestations), testing for *GATA2* mutation should be considered. When a diagnosis of *GATA2* deficiency is made, a multidisciplinary care team, including hematology, infectious disease, pulmonary and vascular specialists, is needed to manage the multiple affected organ systems. Currently, the only therapeutic option with curative potential is allogeneic hematopoietic stem cell transplantation (alloHSCT). Taking into account the mostly familial occurrence of the disease, often an unrelated matched donor search will be performed. The optimal time frame for alloHSCT has not yet been defined. Management of other medical parameters (vaccinations, chemoprophylaxis, antibiotics, stockings, lymphatic drainage etc.) is of great importance.



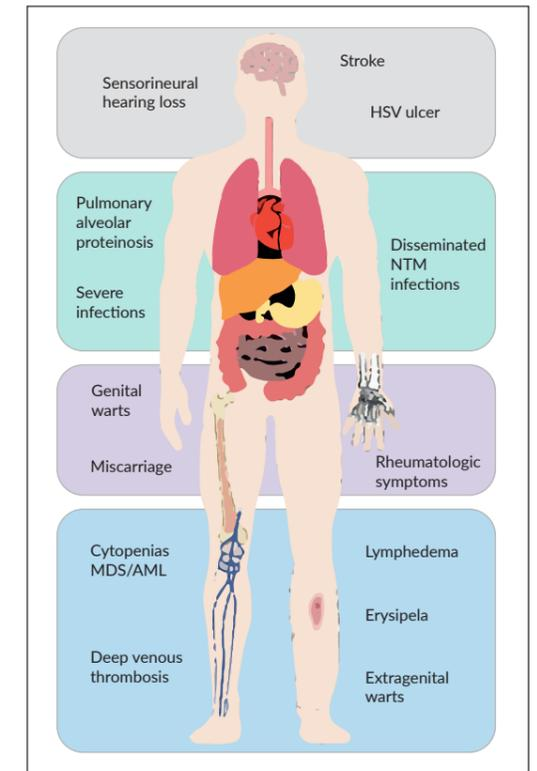

**Figure 1.** Symptoms associated with *GATA2* deficiency. AML, acute myeloid leukemia; HSV, herpes simplex virus; NTM, nontuberculous mycobacterial; MDS, myelodysplastic syndromes.

## METHODS

Initially, the two index patients (father and son) had a full medical examination, including personal and family history, blood parameters and genetic analysis, bone marrow (BM) cytogenetic analysis and next-generation sequencing (NGS). In the second step, the other members of the pedigree were investigated over three generations. Medical reports were available from the deceased mother/grandmother of the two index patients. All patients described in this report provided their written informed consent.

Genetic testing for *GATA2* mutations in the two index patients was performed at the University Hospital Bern. DNA was extracted from leukocytes from the peripheral blood, using the NucleoSpin tissue kit (Macherey-Nagel). Using the primers described by Pasquet et al. (2013),<sup>6</sup> the gene was amplified by polymerase chain reaction (PCR) for Sanger sequencing. With the availability of NGS at the University Hospital Zurich, further testing, including all close relatives, was carried out there, using the TruSight Myeloid Sequencing Panel (Illumina) on the MiSeq (Illumina) platform.

A literature search on *GATA2* deficiency was carried out in PubMed using the terms “*GATA2*”, “*GATA2* deficiency” and “Emberger syndrome”. Included were English articles published until April 2020.

## CASE REPORT

Two patients (father [Patient 2] and son [Patient 4]) were referred to our service by their general practitioner who remarked unilateral lymphedema and fluctuating cytopenias in both.

The patients' family history was noteworthy for the deceased mother of Patient 2 (referred to as Patient 1) who had been diagnosed with MDS at age 47. Otherwise, there were no known hematological diseases in the family. A thorough investigation of the pedigree of the two index patients then led us to a total of six newly diagnosed patients with *GATA2* deficiency with the phenotype of Emberger syndrome (Figure 2). A summary of the investigated family members is reported in Table 1.

Patient 1 (female, born 1944) had been diagnosed with hypoplastic MDS at 47 years of age following pleuropneumonia. Diagnostic work-up showed a low-risk situation and due to the sufficient peripheral blood values (neutrophils 1.3 G/L, platelets 159 G/L, no anemia), a “watch and wait” approach was chosen. Ten years later, the patient progressed to AML with multiple infectious complications. Allogeneic transplantation was performed with rapid relapse five months later. Patient 1 died soon thereafter at the age of 59 years. No *GATA2* analysis was performed.

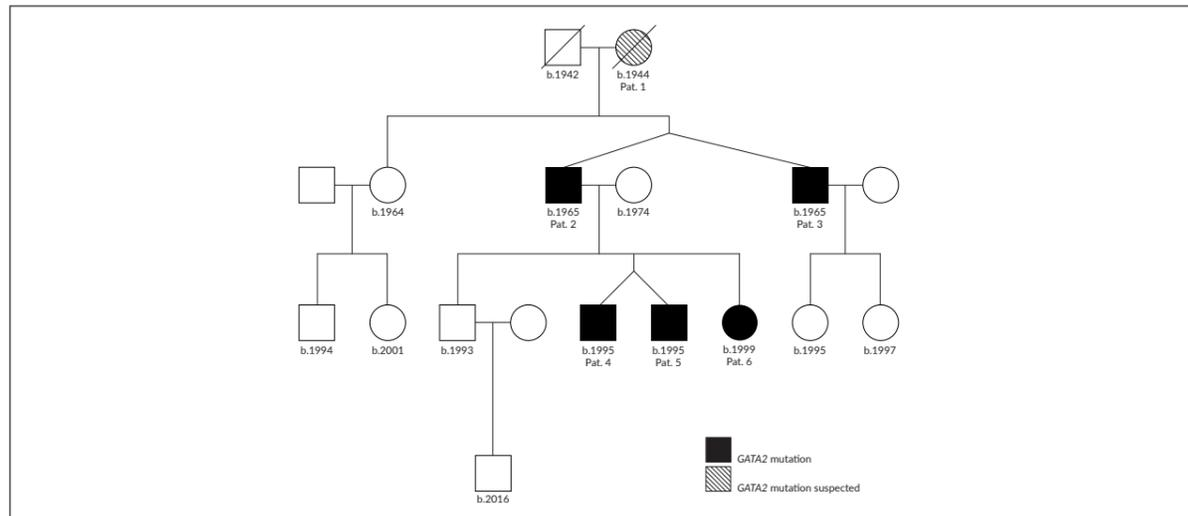

**Figure 2.** Pedigree detailing the familial relationships of patients 1–6. b, birth year; Pat, patient.

Patient 2 (male, born 1965; index patient) presented with congenital lymphedema of the right leg (**Figure 3A**), an abundant history of about 25 erysipelas (many resulting in the need for antibiotic treatment and hospitalization) and mild, fluctuating neutropenia (0.9 G/L). Personal history revealed further complications like recurring plantar warts, fungal infections of toes and nails, several events of pneumonia, moderate sensorineural hearing loss and ptosis of the left eye. BM biopsy was hypocellular and showed some dysplastic features, though not enough to be conclusive of MDS.

Genotyping revealed a normal karyotype. Experimental genetic testing revealed a *GATA2* mutation W360R, affecting the second zinc finger region of the protein.

Patient 3 (male, born 1965) is a monozygotic twin of Patient 2. Bilateral lymphedema occurred much later than in his brother, at about 50 years of age. Peripheral blood values were normal, the personal history revealed severe pneumonia and a bout of shingles. He also reported impaired hearing but no other known complications of Emberger Syndrome. A baseline BM



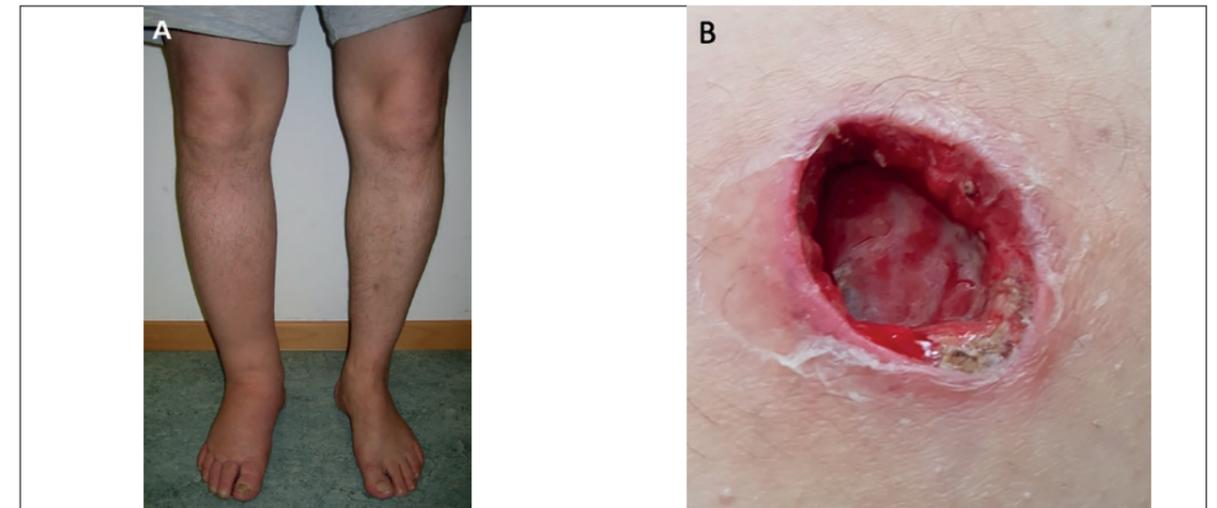

**Figure 3.** Clinical findings of A) Patient 2 and B) Patient 4. A) Lymphoedema of the right leg (Patient 2); B) *Staphylococcus aureus* abscess (10 cm), left thigh (Patient 4).

examination showed similar findings to those of his twin, including a normal karyotype and *GATA2* mutation.

Patient 4 (male, born 1995; index patient) became conspicuous in his youth with fluctuating lymphocytopenia and thrombocytopenia. At the age of 18 years, lymphedema of the left leg occurred together with repeated erysipelas, some of them requiring hospitalization. Further complications were severe bilateral pneumonia, a history of warts and a vast cutaneous abscess on the left thigh measuring 10 cm

(**Figure 3B**) in diameter. Borderline hypogammaglobulinemia was identified. BM examination revealed a normocellular and sporadically hypocellular BM, with findings consistent with MDS with multilineage dysplasia (MDS-MLD) (World Health Organization [WHO] 2016) (**Figure 4**). Genotyping revealed a normal karyotype and experimental genetic testing the same *GATA2* mutation. NGS further revealed a *CUX1* mutation of unknown significance, which has not yet been described (**Table 1**).

**Table 1. Patient data summarized.** <sup>1</sup>Unclear, onset of MDS; <sup>2</sup>At onset of MDS. AML, acute myeloid leukemia; MDS-MLD, myelodysplastic syndrome with multilineage dysplasia; WBC, white blood cells; WHO, World Health Organization.

No.	Age at Appearance of First Symptoms	Sex	Karyotype	Blood Values (Abnormal Findings Only)	Bone Marrow	Further Clinical Symptoms
1	47 years <sup>1</sup>	f	unknown	WBC 1.9 G/L lymphocytes 0.7 G/L neutrophils 0.8 G/L monocytes 0.08 G/L <sup>2</sup>	AML M2 (FAB)	possible lymphedema, recurring infections, bleeding, Raynaud's phenomenon, aphthous stomatitis
2	childhood	m	<i>GATA2</i> (p.Trp360Arg)	WBC 2.0 G/L lymphocytes 1.0 G/L neutrophils 0.9 G/L monocytes 0.1 G/L	hypocellular, few dysplastic findings	unilateral lymphedema, hearing loss, recurring erysipelas, severe pneumonia, warts
3	50 years	m	<i>GATA2</i> (p.Trp360Arg)	no abnormal values	few dysplastic findings	bilateral lymphedema, pneumonia, shingles
4	18 years	m	<i>GATA2</i> (p.Trp360Arg) <i>CUX1</i> (p.Leu153His)	WBC 2.7 G/L lymphocytes 1.3 G/L neutrophils 1.0 G/L monocytes 0.1 G/L	MDS-MLD (WHO 2016)	unilateral lymphedema, recurring erysipelas, bilateral pneumonia, warts
5	20 years	m	<i>GATA2</i> (p.Trp360Arg) <i>ZRS22</i> (p.Phe52LeufsTer7)	no abnormal values	no definite dysplastic findings	bilateral lymphedema, warts
6	19 years	f	<i>GATA2</i> (p.Trp360Arg) <i>STAG2</i> (p.Cal767GlufsTer11) monosomy 7	Hb 11.0 g/dl WBC 2.6 G/L neutrophils 1.0 G/L	hypocellular, no definite dysplastic findings	warts, aphthous stomatitis, herpes labialis



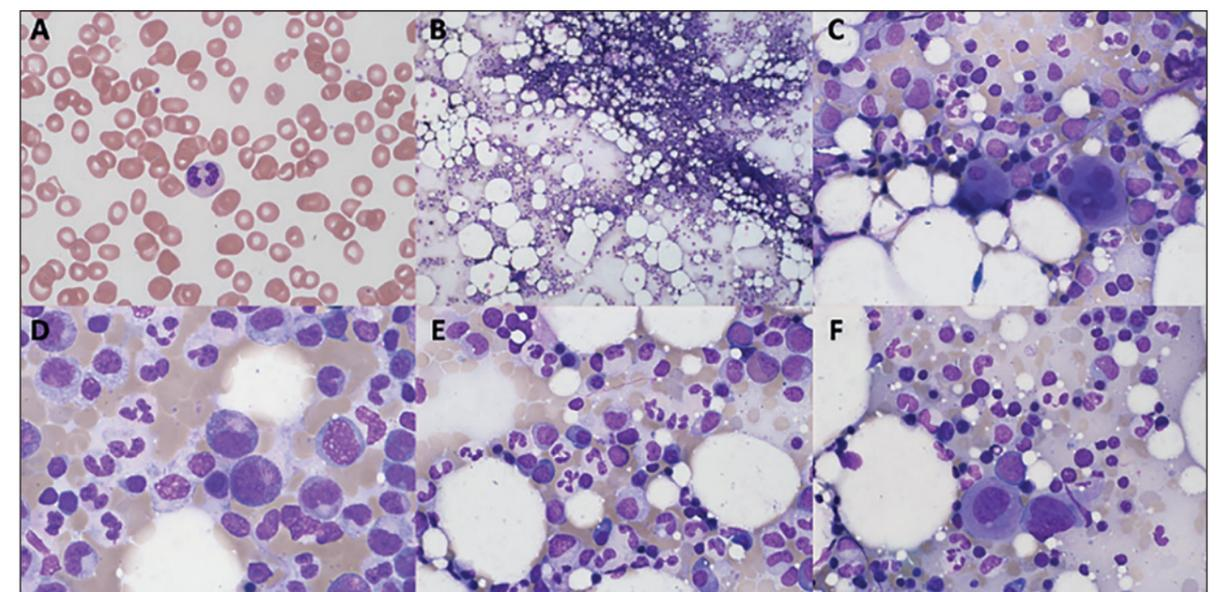

**Figure 4.** A) Blood smear and B–F) bone marrow biopsy (BM) of Patient 4. A) Pseudo-Pelger-Huët cell (630x); B) locally hypocellular BM (100x); C) binucleated megakaryocyte, micromegakaryocyte and nuclear hypersegmentation in granulopoiesis (630x); D) multiple pseudo-Pelger-Huët cells and agranular neutrophils (630x); E) agranular granulopoiesis and hypersegmentation in granulopoiesis (630x); F) hypolobulated megakaryocyte and pseudo-Pelger-Huët cell (630x).

Patient 5 (male, born 1995) is a dizygotic twin of Patient 4. He became symptomatic at the age of 20 years with bilateral lymphedema of the legs. His personal history included extensive warts on both hands and feet, but only one severe infection following an open fracture of his left arm in childhood. Blood values were normal and BM had no signs of dysplasia. *GATA2* mutation was confirmed by NGS, where a truncating mutation in *ZRSR2* was found (Table 1). He is the only one with a 10/10 human leukocyte antigens (HLA) matching to the unaffected brother.

Patient 6 (female, born 1999) is the younger sister of patients 4 and 5. She had a severe unspecified infection at the age of one, with no available records. Like her deceased grandmother (Patient 1), she suffers from recurrent stomatitis. She also reported the appearance of small blisters on her face if subjected to cold temperatures. Mild anemia and neutropenia (hemoglobin 110 G/L, neutrophils 0.9 G/L) were present. Further examinations showed a hypocellular BM without definitive dysplastic features or blasts, but with a presence of monosomy 7, *GATA2* mutation and a truncating mutation in *STAG2* (Table 1).

Patients 2–6 are being followed closely by the local hematologist for blood values, further genetic aberrations and phenotype. All were vaccinated against human papillomavirus (HPV) and annually against influenza. Lymphedema was treated extensively with physical measures (tapes, lymphatic drainage) while warts were handled topically.

## REVIEW OF THE LITERATURE

### Genetics

*GATA2* is located on the long arm of chromosome 3 at position 21.3 (3q21.3).<sup>16</sup> It encodes for a zinc finger transcription factor that is a member of a highly conserved family of transcription factors binding to the consensus DNA sequence (T/A)GATA(A/G) and thus regulates multiple target genes.<sup>17</sup> *GATA2* is involved in hematopoiesis<sup>18</sup> (essential for the development and maintenance of the pool of hematopoietic stem cells [HSC] and progenitor cells<sup>19</sup>), urogenital development,<sup>20</sup> neural development<sup>21,22</sup> and genesis of lymph vessels.<sup>23,24</sup> Additionally, it is found to be highly involved in megakaryocyte development.<sup>25</sup> Mutations in *GATA2* can be largely divided into 3 groups: 1) truncating nonsense mutations, frameshifts and large gene deletions before or within zinc finger 2 (ZF2) domain; 2) missense mutations and in-frame deletions in ZF2; 3) non-coding mutations in intron 5 within the regulatory site.<sup>1-4,23,26,27</sup> The genetic mutation found in our cohort (p.W360R) is a missense mutation in ZF2, which has been previously reported by Zhang et al. (2015).<sup>28</sup> It disrupts a highly conserved LWRR motif, which can be found in both zinc fingers across the GATA family and is predicted to disturb the folding of ZF2,<sup>28</sup> thus interfering

with the DNA binding of *GATA2*. *GATA2* mutation is usually transmitted by autosomal dominant inheritance (germline mutation), but sporadic occurrence is possible.<sup>29</sup> Somatic mutations in *GATA2* are rare and sometimes encountered in MDS<sup>30</sup> or AML.<sup>31</sup> One particular gain of function mutation (p.L359V) is associated with blast transformation of chronic myeloid leukemia,<sup>32</sup> suggesting that regulation of *GATA2* within a narrow range is critical.<sup>7</sup> A clear genotype-phenotype relationship has not been established so far. Nevertheless, some phenotypic components appear to be dependent on the type of mutation. For instance, frameshift mutations are associated with earlier disease manifestation and more severe immune deficits, while carrying a lower risk of malignancy as compared with missense mutations.<sup>33,34</sup>

### Epidemiology

The prevalence of *GATA2* deficiency is unknown. In a small series of familial MDS/AML cases, *GATA2* mutations were identified in 4 of 13 concerned families (33%).<sup>4</sup> Respectively, in a study with idiopathic BM failure, *GATA2* mutations were identified in 5 of 71 patients, being the most commonly identified in an 85-gene panel.<sup>28</sup> In an international study of pediatric and adolescent cases, germline *GATA2* mutations were identified in 7% of patients with primary MDS and none with secondary MDS.<sup>9</sup> Notably, only half of these patients with identified *GATA2* mutation showed symptoms indicative of Emberger syndrome, MonoMAC or DCML. Among patients with monosomy 7, the prevalence reached 37%. Yet, the absence of a suggestive family history should not rule out *GATA2* deficiency, because germline mutations in *GATA2* are known to occur *de novo*.<sup>2,9,28</sup> In a series of 57 patients with germline *GATA2* mutations, analyzed by the National Institute of Health (NIH), the age at the initial clinical presentation was 20 years (range: 5 months to 78 years).<sup>7</sup> Initial clinical manifestations were infections (64%; 32% viral, 28% disseminated mycobacterial, 4% invasive), MDS/AML (21%) and lymphedema (9%). Notably, 50% of 20-year-old and 16% of 40-year-old patients remained asymptomatic. Clinical manifestations affected overall survival with only 67% surviving 20 years after the onset of initial symptoms.<sup>7,8</sup>

### Clinical findings

As *GATA2* is involved in the development of different tissues, mutations in *GATA2* can lead to urogenital (malformation, miscarriage), endocrine (hypothyroidism), vascular (thromboembolism, lymphedema), rheumatologic (arthralgia, panniculitis, erythema nodosum) and constitutional changes (dysmorphic features such as long tapering fingers, neck webbing, epicanthic folds, and bi- and unilateral ptosis), as well as autoimmune diseases (lupus, primary biliary cirrhosis and multiple sclerosis). The most important findings are summarized in Figure 1.

The most commonly found clinical features are (severe or recurrent) infections, particularly viral infections with HPV

(persistent warts, dysplasia), herpes virus (severe primary infection, recurrent stomatitis) and varicella-zoster virus (VZV) (severe cases).<sup>7,35</sup> Moreover, (disseminated) non-tuberculous mycobacteria (NTM) and other bacterial infections (skin and soft tissue infections, pneumonia, sepsis), as well as invasive fungal infections, are not uncommon.<sup>7,35</sup>

### Blood and bone marrow

Hematologic parameters may be normal before the development of MDS<sup>4,7</sup> or may show monocytopenia, lymphopenias of B, NK and CD4<sup>+</sup> T cells,<sup>7</sup> and/or, less frequently, chronic neutropenia.<sup>6</sup> Cytopenias may progress over time in asymptomatic individuals. Overall, MDS/AML develops in approximately 50–70% of affected individuals.<sup>33,36</sup> BM aspirations and biopsies of patients with *GATA2* deficiency often reveal significant BM fibrosis (70–75% vs 5–10% in *de novo* MDS) and a hypocellular BM, whereas hypercellular BM may be an early sign of progression.<sup>11,37</sup> Since *GATA2* is also highly involved in megakaryocyte development,<sup>25</sup> megakaryocytes may give morphological clues towards *GATA2* deficiency: both atypically large and small megakaryocytes (micromegakaryocytes) are possible, with peripheralized and separated nuclear lobes.<sup>38</sup> Karyotype is frequently aberrant, most commonly with monosomy 7 or trisomy 8.<sup>4,7,9,39,40</sup> Children with MDS and monosomy 7 should further be investigated for *GATA2* mutation.<sup>9</sup> Furthermore, somatic mutations in *ASXL1* are frequently present at the time of malignant transformation.<sup>41</sup> As in sporadic disease, *ASXL1* mutation is associated with poor prognosis.<sup>41,42</sup>

### Diagnostic work-up

If *GATA2* mutation is suspected (Figure 1), a baseline peripheral blood draw, as well as a BM cytology and biopsy (with karyotype analysis), should be performed; nowadays, NGS is mandatory.<sup>14</sup> A careful inspection of the skin (warts, abscesses, ptosis, etc.) followed by pulmonary exploration is advised. Family and personal history are of inestimable value. Regular monitoring of blood values with differentials is highly recommended to detect any changes suggestive of both (worsening) immunodeficiency or development of MDS/AML. If any worrisome changes are seen, a repeat of the BM examination should be considered.

### Therapy

Initially, therapy is often symptomatic containing antibiotics, virostatics, lymphatic drainage, tapes, etc. Patients should be closely monitored for any sign of malignancy or immunodeficiency. The only therapeutic action with a curative approach is alloHSCT but data on its timing remain vague and sparse. AlloHSCT is recommended earlier than in *de novo* MDS,<sup>43</sup> especially in carriers of *ASXL1* mutations,<sup>44</sup> depending on frequency of transfusions, clonal cytogenetic abnormalities, grading of dysplasia or severity of recurrent infections, among other factors.<sup>14</sup> To date, there are only two small prospective studies on alloHSCT in patients with

*GATA2* mutations.<sup>37,45</sup> A larger prospective trial is currently ongoing.<sup>46</sup> Larger datasets exist in a retrospective manner, notably a pediatric cohort with 57 patients,<sup>9</sup> as well as a mixed-age cohort with 79 patients.<sup>34</sup> Both studies were not primarily focused on the therapeutic approach but provided some data, which otherwise is largely anecdotal. Nevertheless, experts generally agree that alloHSCT should be performed, especially as it is the only curative option for both MDS/AML and many organ manifestations.

### Prophylaxis

Due to the susceptibility to viral infections, vaccination against HPV and VZV, as well as the yearly influenza vaccination, should be considered.<sup>7</sup> Otherwise, viral infections could pose a life-threatening risk with worsening immunodeficiency.

## DISCUSSION

Emberger syndrome is, among others, a syndromic presentation of *GATA2* deficiency, which presents with lymphedema, warts, deafness and propensity to (often life-threatening) infections, as well as the development of MDS/AML.<sup>1-3,7,40</sup> Our series of five patients with confirmed and one patient with highly suspected *GATA2* haploinsufficiency over three generations illustrates some key points in the management of *GATA2* deficiency syndromes. First, suspicion of the presence of an underlying disorder is indispensable. Here, the general practitioner noticed uncommon concordant features in the father and son (both patients of his) and referred them to the local hematologist. Second, the evolution of MDS at a young age should always raise suspicion of an underlying genetic disposition.<sup>15</sup> If confirmed, familial testing should be initiated. Third, although all carriers of the same *GATA2* mutation, clinical course may be rather different within the same family, denying genotype-phenotype correlation to a certain extent. Nevertheless, our cohort consistently presented with mainly Emberger-linked symptoms. Fourth, once a diagnosis is established, regular clinical and laboratory check-ups every three to six months (depending mainly on blood values, the presence of further prognostically relevant aberrations and mutations, as well as associated syndromes) are crucial to monitor the disease and its complications. Fifth, due to the scarcity of relevant studies, it is difficult to define the optimal time point to proceed to alloHSCT, which is the only curative approach. Most experts propose not to wait as long as in MDS without genetic disposition.<sup>14,43</sup> In our case, there was one unaffected sibling in each generation of the pedigree, with Patient 5 being the only one with a related possible donor. Therefore, an unrelated matched donor search should be initiated early. Alternatively, haploidentical-related donors may frequently be available, however better strategies to prevent fatal graft versus host disease (GvHD) and graft rejection are needed.<sup>47</sup>

**Funding**

No funds, grants or other support was received.

**Conflicts of interest/Competing interests**

The authors have no relevant financial or non-financial interests to disclose.

**Ethics approval**

For this case report, an ethical approval is not necessary, since it does not fall under the Swiss Human Research Act. Informed consent for the usage of patient data has been obtained.

**Consent to participate**

Informed consent was obtained from all individual participants included in the study.

**Consent for publication**

The participants have consented to the submission of the case report to the journal.

- Ostergaard P, Simpson MA, Connell FC, et al. Mutations in GATA2 cause primary lymphedema associated with a predisposition to acute myeloid leukemia (Emberger syndrome). *Nat Genet.* 2011;43(10):929-931. doi:10.1038/ng.923
- Hsu AP, Sampaio EP, Khan J, et al. Mutations in GATA2 are associated with the autosomal dominant and sporadic monocytopenia and mycobacterial infection (MonoMAC) syndrome. *Blood.* 2011;118(10):2653-2655. doi:10.1182/blood-2011-05-356352
- Dickinson RE, Griffin H, Bigley V, et al. Exome sequencing identifies GATA-2 mutation as the cause of dendritic cell, monocyte, B and NK lymphoid deficiency. *Blood.* 2011;118(10):2656-2658. doi:10.1182/blood-2011-06-360313
- Hahn CN, Chong CE, Carmichael CL, et al. Heritable GATA2 mutations associated with familial myelodysplastic syndrome and acute myeloid leukemia. *Nat Genet.* 2011;43(10):1012-1017. doi:10.1038/ng.913
- Townsley DM, Hsu A, Dumitriu B, et al. Regulatory Mutations in GATA2 Associated with Aplastic Anemia. *Blood.* 2012;120(21):3488-3488. doi:10.1182/blood.V120.21.3488.3488
- Pasquet M, Bellané-Chantelot C, Tavittian S, et al. High frequency of GATA2 mutations in patients with mild chronic neutropenia evolving to MonoMac syndrome, myelodysplasia, and acute myeloid leukemia. *Blood.* 2013;121(5):822-829. doi:10.1182/blood-2012-08-447367
- Spinner MA, Sanchez LA, Hsu AP, et al. GATA2 deficiency: a protean disorder of hematopoiesis, lymphatics, and immunity. *Blood.* 2014;123(6):809-821. doi:10.1182/blood-2013-07-515528
- Ishida H, Imai K, Honma K, et al. GATA-2 anomaly and clinical phenotype of a sporadic case of lymphedema, dendritic cell, monocyte, B- and NK-cell (DCML) deficiency, and myelodysplasia. *Eur J Pediatr.* 2012;171(8):1273-1276. doi:10.1007/s00431-012-1715-7
- Wlodarski MW, Hirabayashi S, Pastor V, et al. Prevalence, clinical characteristics, and prognosis of GATA2-related myelodysplastic syndromes in children and adolescents. *Blood.* 2016;127(11):1387-97; quiz 1518. doi:10.1182/blood-2015-09-669937
- Emberger JM, Navarro M, Dejean M, Izarn P. [Deaf-mutism, lymphedema of the lower limbs and hematological abnormalities (acute leukemia, cytopenia) with autosomal dominant transmission]. *J Genet Hum.* 1979;27(3):237-245.
- Calvo KR, Vinh DC, Maric I, et al. Myelodysplasia in autosomal dominant and sporadic monocytopenia immunodeficiency syndrome: diagnostic features and clinical implications. *Haematologica.* 2011;96(8):1221-1125. doi:10.3324/haematol.2011.041152
- Vinh DC, Patel SY, Uzel G, et al. Autosomal dominant and sporadic monocytopenia with susceptibility to mycobacteria, fungi, papillomaviruses, and myelodysplasia. *Blood.* 2010;115(8):1519-1529. doi:10.1182/blood-2009-03-208629
- Bigley V, Collin M. Dendritic cell, monocyte, B and NK lymphoid deficiency defines the lost lineages of a new GATA-2 dependent myelodysplastic syndrome. *Haematologica.* 2011;96(8):1081-1083. doi:10.3324/haematol.2011.048357
- Churpek JE, Lorenz R, Nedumgottil S, et al. Proposal for the clinical detection and management of patients and their family members with familial myelodysplastic syndrome/acute leukemia predisposition syndromes. *Leuk Lymphoma.* 2013;54(1):28-35. doi:10.3109/10428194.2012.701738
- Babushok DV, Bessler M. Genetic predisposition syndromes: when should they be considered in the work-up of MDS? *Best Pract Res Clin Haematol.* 2015;28(1):55-68. doi:10.1016/j.beha.2014.11.004
- Wieser R, Volz A, Vinatzer U, et al. Transcription factor GATA-2 gene is located near 3q21 breakpoints in myeloid leukemia. *Biochem Biophys Res Commun.* 2000;273(1):239-245. doi:10.1006/bbrc.2000.2947
- Orkin SH. GATA-binding transcription factors in hematopoietic cells. *Blood.* 1992;80(3):575-581.
- Tsai FY, Keller G, Kuo FC, et al. An early haematopoietic defect in mice lacking the transcription factor GATA-2. *Nature.* 1994;371(6494):221-226. doi:10.1038/371221a0
- Tsai FY, Orkin SH. Transcription factor GATA-2 is required for proliferation/survival of early hematopoietic cells and mast cell formation, but not for erythroid and myeloid terminal differentiation. *Blood.* 1997;89(10):3636-3643.
- Zhou Y, Lim KC, Onodera K, et al. Rescue of the embryonic lethal hematopoietic defect reveals a critical role for GATA-2 in urogenital development. *EMBO J.* 1998;17(22):6689-6700. doi:10.1093/emboj/17.22.6689
- Charles MA, Saunders TL, Wood WM, et al. Pituitary-specific Gata2 knockout: effects on gonadotrope and thyrotrope function. *Mol Endocrinol.* 2006;20(6):1366-1377. doi:10.1210/me.2005-0378
- Kala K, Haugas M, Lillevali K, et al. Gata2 is a tissue-specific post-mitotic selector gene for midbrain GABAergic neurons. *Development.* 2009;136(2):253-262. doi:10.1242/dev.029900
- Kazenwadel J, Secker GA, Liu YJ, et al. Loss-of-function germline GATA2 mutations in patients with MDS/AML or MonoMAC syndrome and primary lymphedema reveal a key role for GATA2 in the lymphatic vasculature. *Blood.* 2012;119(5):1283-1291. doi:10.1182/blood-2011-08-374363
- Kazenwadel J, Betterman KL, Chong CE, et al. GATA2 is required for lymphatic vessel valve development and maintenance. *J Clin Invest.* 2015;125(8):2979-2994. doi:10.1172/JCI78888
- Terui K, Takahashi Y, Kitazawa J, Toki T, Yokoyama M, Ito E. Expression of transcription factors during megakaryocytic differentiation of CD34+ cells from human cord blood induced by thrombopoietin. *Tohoku J Exp Med.* 2000;192(4):259-273. doi:10.1620/tjem.192.259
- Johnson KD, Hsu AP, Ryu MJ, et al. Cis-element mutated in GATA2-dependent immunodeficiency governs hematopoiesis and vascular integrity. *J Clin Invest.* 2012;122(10):3692-3704. doi:10.1172/JCI161623
- Hsu AP, Johnson KD, Falcone EL, et al. GATA2 haploinsufficiency caused by mutations in a conserved intronic element leads to MonoMAC syndrome. *Blood.* 2013;121(19):3830-7, S1-7. doi:10.1182/blood-2012-08-452763
- Zhang MY, Keel SB, Walsh T, et al. Genomic analysis of bone marrow failure and myelodysplastic syndromes reveals phenotypic and diagnostic complexity. *Haematologica.* 2015;100(1):42-48. doi:10.3324/haematol.2014.113456
- Collin M, Dickinson R, Bigley V. Hematopoietic and immune defects associated with GATA2 mutation. *Br J Haematol.* 2015;169(2):173-187. doi:10.1111/bjh.13317
- Papaemmanuil E, Gerstung M, Malcovati L, et al. Clinical and biological implications of driver mutations in myelodysplastic syndromes. *Blood.* 2013;122(22):3616-3627; quiz 3699. doi:10.1182/blood-2013-08-518886
- Shiba N, Funato M, Ohki K, et al. Mutations of the GATA2 and CEBPA genes in paediatric acute myeloid leukaemia. *Br J Haematol.* 2014;164(1):142-145. doi:10.1111/bjh.12559
- Zhang SJ, Ma LY, Huang QH, et al. Gain-of-function mutation of GATA-2 in acute myeloid transformation of chronic myeloid leukemia. *Proc Natl Acad Sci U S A.* 2008;105(6):2076-2081. doi:10.1073/pnas.0711824105
- Dickinson RE, Milne P, Jardine L, et al. The evolution of cellular deficiency in GATA2 mutation. *Blood.* 2014;123(6):863-874. doi:10.1182/blood-2013-07-517151
- Donadieu J, Lamant M, Fieschi C, et al. Natural history of GATA2 deficiency in a survey of 79 French and Belgian patients. *Haematologica.* 2018;103(8):1278-1287. doi:10.3324/haematol.2017.181909
- Simonis A, Fux M, Nair G, et al. Allogeneic hematopoietic cell transplantation in patients with GATA2 deficiency—a case report and comprehensive review of the literature. *Ann Hematol.* 2018;97(10):1961-1973. doi:10.1007/s00277-018-3388-4
- Micol JB, Abdel-Wahab O. Collaborating constitutive and somatic genetic events in myeloid malignancies: ASXL1 mutations in patients with germline GATA2 mutations. *Haematologica.* 2014;99(2):201-203. doi:10.3324/haematol.2013.101303
- Grossman J, Cuellar-Rodriguez J, Gea-Banadoche J, et al. Nonmyeloablative allogeneic hematopoietic stem cell transplantation for GATA2 deficiency. *Biol Blood Marrow Transplant.* 2014;20(12):1940-1948. doi:10.1016/j.bbmt.2014.08.004
- Ganapathi KA, Townsley DM, Hsu AP, et al. GATA2 deficiency-associated bone marrow disorder differs from idiopathic aplastic anemia. *Blood.* 2015;125(1):56-70. doi:10.1182/blood-2014-06-580340
- Fisher KE, Hsu AP, Williams CL, et al. Somatic mutations in children with GATA2-associated myelodysplastic syndrome who lack other features of GATA2 deficiency. *Blood Adv.* 2017;1(7):443-448. doi:10.1182/bloodadvances.2016002311
- Mansour S, Connell F, Steward C, et al. Emberger syndrome—primary lymphedema with myelodysplasia: report of seven new cases. *Am J Med Genet A.* 2010;152A(9):2287-2296. doi:10.1002/ajmg.a.33445
- West RR, Hsu AP, Holland SM, Cuellar-Rodriguez J, Hickstein DD. Acquired ASXL1 mutations are common in patients with inherited GATA2 mutations and correlate with myeloid transformation. *Haematologica.* 2014;99(2):276-281. doi:10.3324/haematol.2013.090217
- Bödör C, Renneville A, Smith M, et al. Germ-line GATA2 p.THR354MET mutation in familial myelodysplastic syndrome with acquired monosomy 7 and ASXL1 mutation demonstrating rapid onset and poor survival. *Haematologica.* 2012;97(6):890-894. doi:10.3324/haematol.2011.054361
- de Witte T, Bowen D, Robin M, et al. Allogeneic hematopoietic stem cell transplantation for MDS and CMML: recommendations from an international expert panel. *Blood.* 2017;129(13):1753-1762. doi:10.1182/blood-2016-06-724500
- West AH, Godley LA, Churpek JE. Familial myelodysplastic syndrome/acute leukemia syndromes: a review and utility for translational investigations. *Ann N Y Acad Sci.* 2014;1310:111-118. doi:10.1111/nyas.12346
- Parta M, Shah NN, Baird K, et al. Allogeneic Hematopoietic Stem Cell Transplantation for GATA2 Deficiency Using a Busulfan-Based Regimen. *Biol Blood Marrow Transplant.* 2018;24(6):1250-1259. doi:10.1016/j.bbmt.2018.01.030
- Allogeneic Hematopoietic Stem Cell Transplant for GATA2 Mutations. ClinicalTrials.gov. [Accessed November 2022]. Available from: <https://clinicaltrials.gov/ct2/show/NCT01861106>.
- Fabriceus WA, Ramanathan M. Review on Haploidentical Hematopoietic Cell Transplantation in Patients with Hematologic Malignancies. *Adv Hematol.* 2016;2016:5726132. doi:10.1155/2016/5726132